



OPEN ACCESS

EDITED AND REVIEWED BY
Giuseppe Dell'Anna,
San Raffaele Hospital (IRCCS), Italy

*CORRESPONDENCE
Salvatore Oliva
✉ salvatore.oliva@uniroma1.it

RECEIVED 30 September 2025
ACCEPTED 17 October 2025
PUBLISHED 28 October 2025

CITATION

Dalpiaz I, Scarallo L, Andreini M, Renzo S,
Russo G, Ruggiero C, Volpe D, Lionetti P and
Oliva S (2025) Correction: The role of
confocal laser endomicroscopy in pediatric
gastrointestinal diseases: a narrative review.
Front. Pediatr. 13:1716668.
doi: 10.3389/fped.2025.1716668

COPYRIGHT

© 2025 Dalpiaz, Scarallo, Andreini, Renzo,
Russo, Ruggiero, Volpe, Lionetti and Oliva.
This is an open-access article distributed
under the terms of the [Creative Commons
Attribution License \(CC BY\)](#). The use,
distribution or reproduction in other forums is
permitted, provided the original author(s) and
the copyright owner(s) are credited and that
the original publication in this journal is cited,
in accordance with accepted academic
practice. No use, distribution or reproduction
is permitted which does not comply with
these terms.

Correction: The role of confocal laser endomicroscopy in pediatric gastrointestinal diseases: a narrative review

Irene Dalpiaz¹, Luca Scarallo^{1,2}, Marco Andreini¹, Sara Renzo¹,
Giusy Russo³, Cosimo Ruggiero³, Danila Volpe³, Paolo Lionetti^{1,2}
and Salvatore Oliva^{3*}

¹Gastroenterology and Nutrition Unit, Meyer Children's Hospital IRCCS, Florence, Italy, ²Department NEUROFARBA, University of Florence, Florence, Italy, ³Pediatric Gastroenterology and Liver Unit, Department of Maternal Infantile and Urological Sciences, Sapienza University of Rome, Rome, Italy

KEYWORDS

confocal laser endomicroscopy, pediatric gastrointestinal diseases, inflammatory bowel diseases, food allergy, functional gastrointestinal disorders

A Correction on

The role of confocal laser endomicroscopy in pediatric gastrointestinal diseases: a narrative review

By Dalpiaz I, Scarallo L, Andreini M, Renzo S, Russo G, Ruggiero C, Volpe D, Lionetti P and Oliva S (2025). Front Pediatr. 13:1681649. doi:10.3389/fped.2025.1681649

Error in figure/table

Wrong content

There was a mistake in **Figure 1** as published. The legend does not correspond to the content of the figure. The corrected **Figure 1** appears below, in the next page.



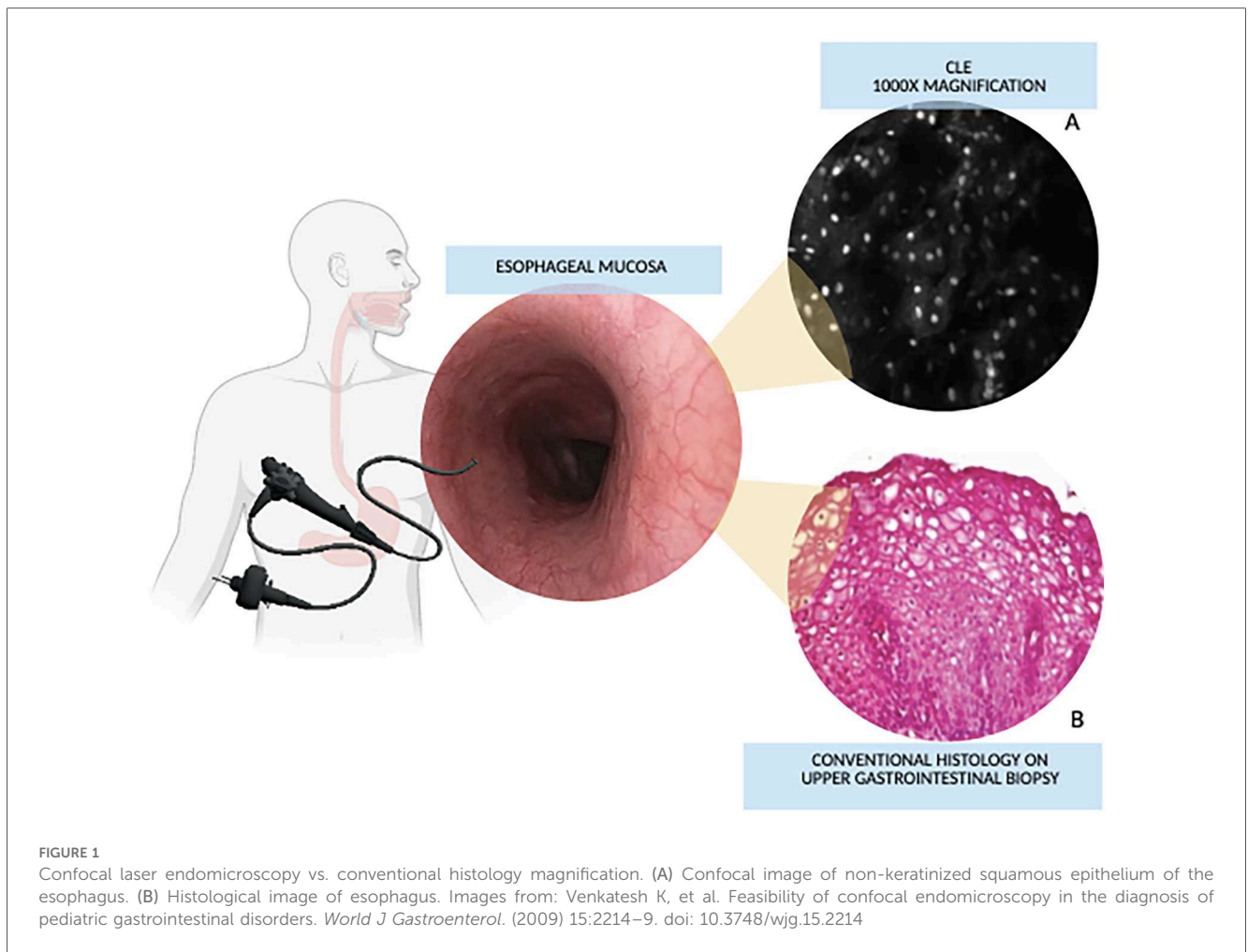

Generative AI statement

Any alternative text (alt text) provided alongside figures in this article has been generated by Frontiers with the support of artificial intelligence and reasonable efforts have been made to ensure accuracy, including review by the authors wherever possible. If you identify any issues, please contact us.

Publisher's note

All claims expressed in this article are solely those of the authors and do not necessarily represent those of their affiliated organizations, or those of the publisher, the editors and the reviewers. Any product that may be evaluated in this article, or claim that may be made by its manufacturer, is not guaranteed or endorsed by the publisher.